

Experience with Sentinel Lymph Node Biopsy in Cervical Cancer Patients in Miguel Servet University Hospital

Yasmina José Gutiérreza*, Laura Baquedano Mainara, Marta Lamarca Ballesteroa, Silvia Ortega Marcillaa, Amparo Borque Ibañeza and Miguel Ángel Ruiz Condea

A Department of Gynecology, Miguel Servet University Hospital, College of Medicine Zaragoza, Spain

*Corresponding author: Yasmina José Gutiérrez, Department of Gynecology, Miguel Servet University Hospital, College of Medicine Zaragoza, Spain

Received:   June 06, 2019

Published:   June 20, 2019

Introduction

The current standard of care for women who will be diagnosed with cervical cancer includes radical hysterectomy or trachelectomy and bilateral pelvic lymphadenectomy. For women with early-stage cervical cancer, lymph node status is the most important prognosticator of survival. However, the majority of these patients will not have lymph node metastases. For women with cervical cancer, ideally we would optimize the identification of positive lymph node spread in the minority of patients while limiting the morbidity of lymph node dissection for the majority of women who will ultimately have negative nodes. For that reason, there is significant interest in validating lymphatic mapping and sentinel node biopsy for women with this disease. The sentinel lymph node is the first node that receives drainage from the primary tumor. Therefore, if the sentinel lymph node is negative for metastasis, the remaining lymph nodes in the nodal basin should also be free of tumor. The use of lymphatic mapping and sentinel lymph node biopsy was first described by Cabanas in 1977. In an effort to decrease complications associated with lymphadenectomy, improve detection of micro metastatic disease, and fine tune our lymphadenectomy anatomic templates, sentinel lymph node (SLN) techniques have been developed and extensively studied in many oncologic fields. As a result, SLN technique is now part of the standard treatment guidelines for the management of breast cancer, melanoma, and more recently, it is being recognized as a safe and reasonable approach in select cases of vulvar cancer. The objective of our study is Introduce sentinel lymph node detection in patients with cervical cancer in our center and participate in the validation of the technique in a multicentric way [1].

Material and Methods

Retrospective descriptive study of the cases of SLN in patients with cervical cancer operated in our center from December 2013

to December 2018. We describe the procedure in our hospital, University Hospital Miguel Sevet from Zaragoza, Spain. Our center is reference center of gynecological oncology of Aragon, Spain. The day before surgery 1mCi/0,5ml nanocoll Technetium 99m was applied into the cervix at 300, 600, 900, and 1200. (Figures 1-2). Blue dye injection (Patentblue) occurred intraoperatively into the cervix at the same locations. We use it only in cases where it is anticipated that the location of the node can be difficult. (Figure 3). Detector gamma probe for laparoscopy is used to perform intraoperative detection of sentynel lymph nodes. (Figures 4-5). All the information about the patients and their datum were transcribed to an information base computerize. We used Statistic Process Social Sciences (SPSS) 20.0 for Windows (Copyright© SPSS Inc., 2006. Licencia Universidad de Zaragoza) to statistical analyses during the study period [2,3].

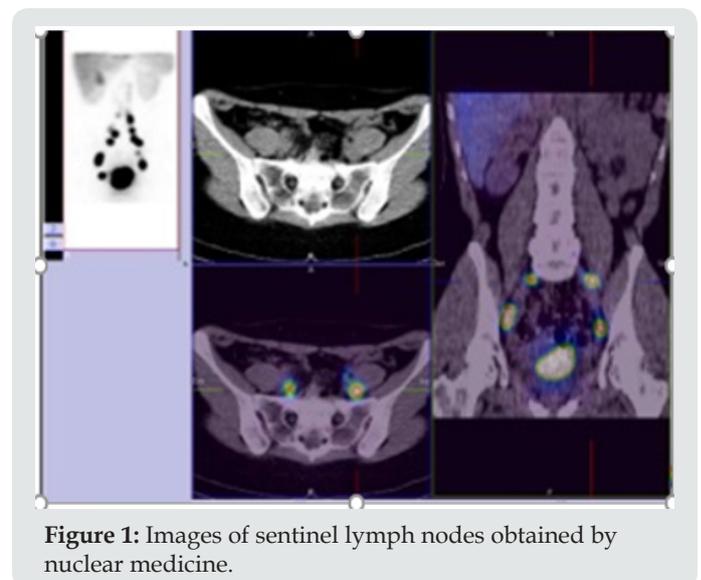

Figure 1: Images of sentinel lymph nodes obtained by nuclear medicine.

Figure 2: Sentinel Lymph node localization



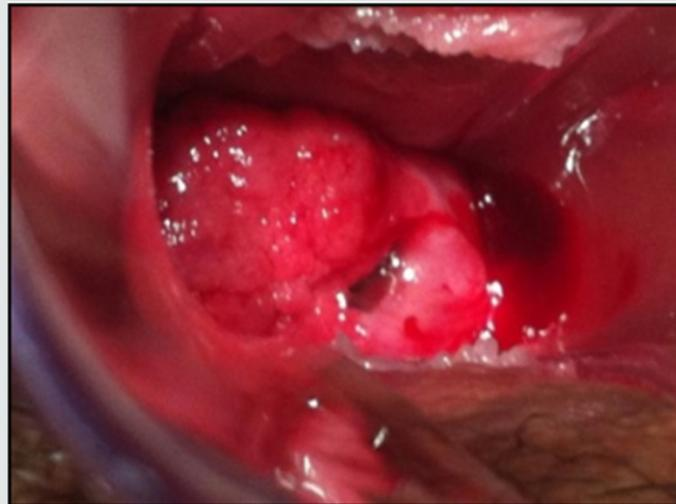

Figure 3: Cervical tumor previous intraoperatively Patentblue injection



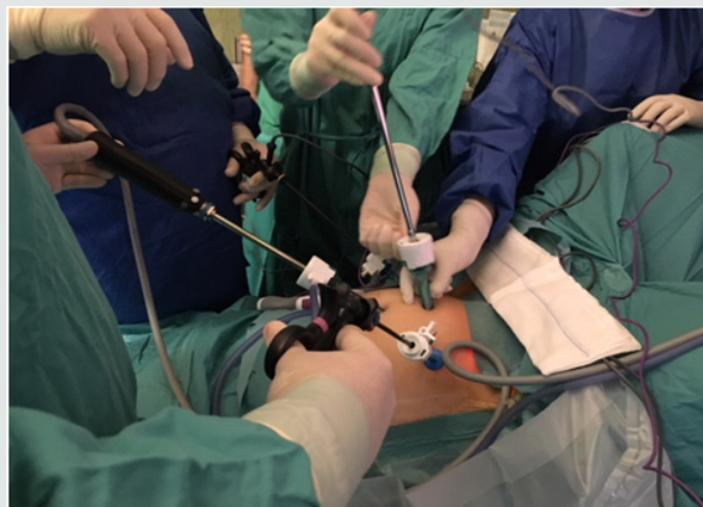

Figure 4: Detector gamma probe for laparoscopy



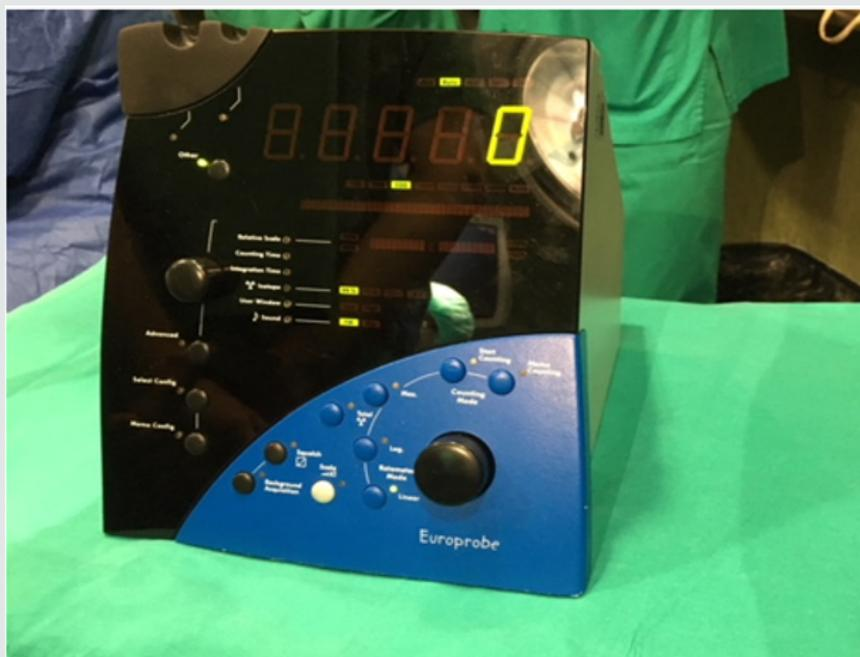

Figure 5: Detector gamma probe for laparoscopy.

Results

Between December 2013 and December 2018, 19 patients with cervical cancer FIGO stage I, II and II underwent SLN detection during primary operation (radical laparoscopic hysterectomy) or in patients with non-surgical stages to determine the condition of the nodes before radiotherapy. (Figures 6-8) show the process of detection of lymph node during surgery with or without the application of patent blue. In all cases a lymphadenectomy was also

performed in the same surgical act because it was an unvalidated technique. The detection rate of SLN was 100%. The false-positive rate was 0 %. After the combined injection, the detection rate, specificity, and positive predictive values were 100%. The sensitivity was 95%. There were only two false negatives discovered. However, in one of these patients the positive node was found in a hemipelvis that did not map. A mean of 2.7 pelvic SLNs were detected. (Figure 9) shows anatomopathological study of sentinel lymph node [4-6].

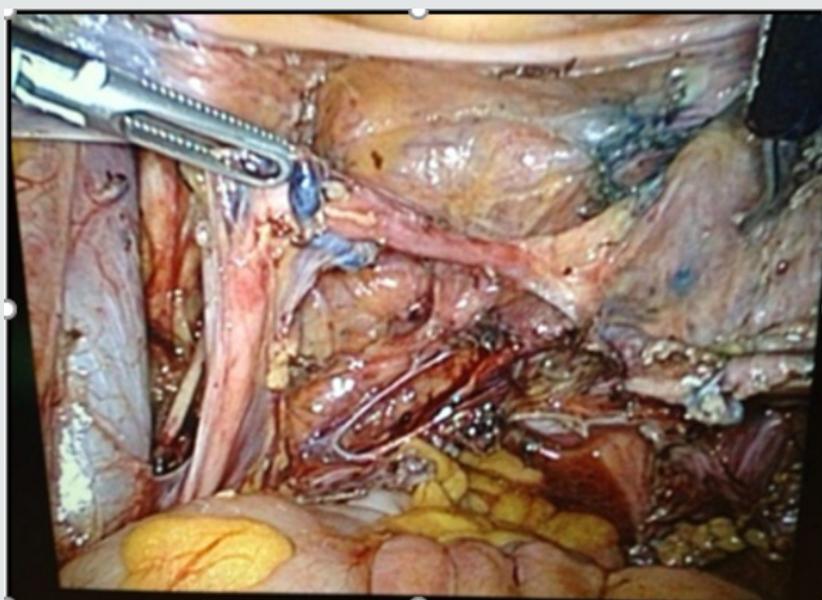

Figure 6: Intraoperative identification of sentinel lymph node with patent blue

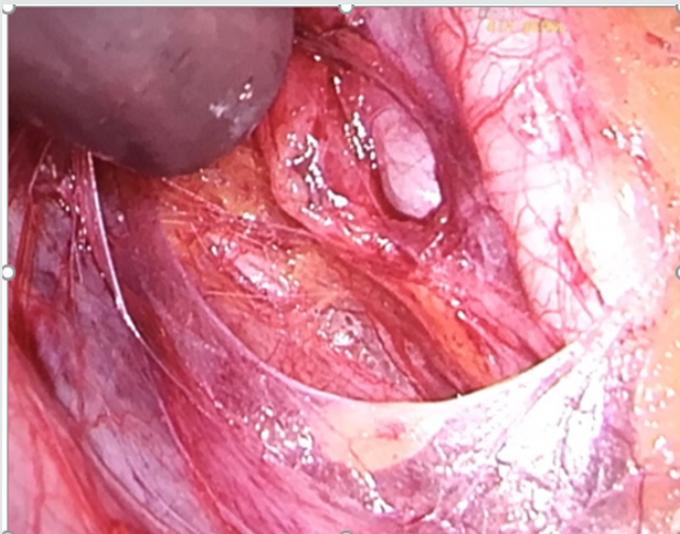

Figure 7: Intraoperative identification of sentinel lymph node without patent blue

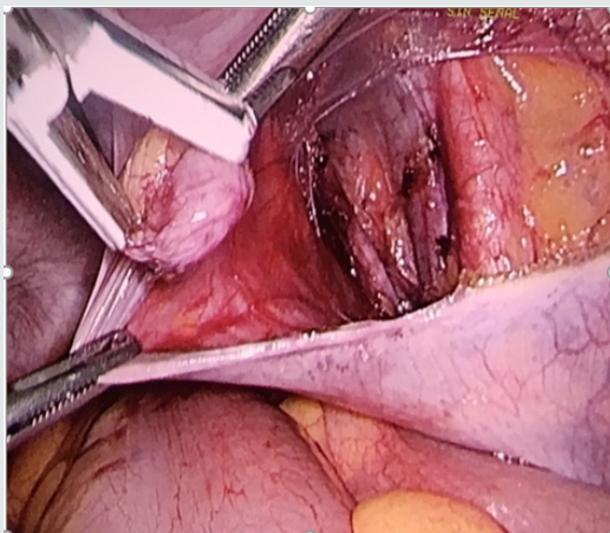

Figure 8: Removal of sentinel lymph node without patent blue.



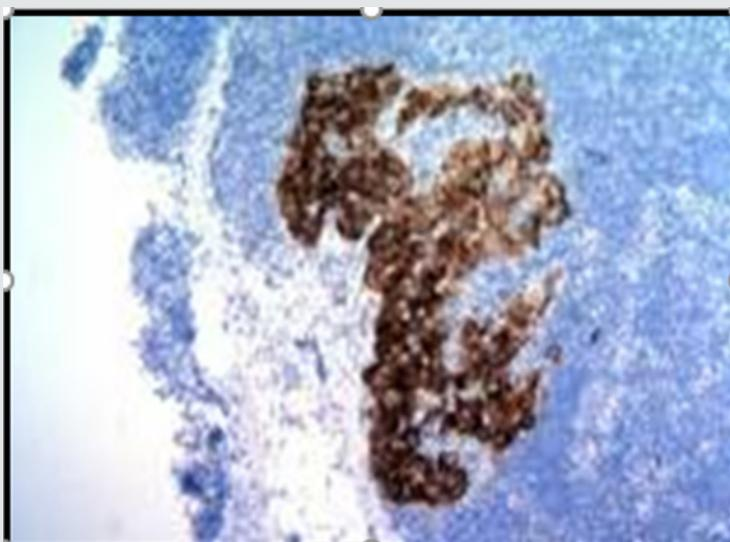

Figure 9: Anatomopathological study of sentinel lymph node

Discussion

Multiple single institution studies have reported their experience with sentinel lymph node biopsy in cervical cancer patients. Though the type of tracer used in each of these studies is widely variable, almost all of them describe excellent negative predictive values, ranging from 88% – 100%. However, sensitivity appears to be more inconsistent [7]. The SENTICOL study is the largest multi-institutional trial of sentinel lymph node biopsy limited to women with early stage cervical cancer. In this study, 139 women with stage IA1 or IB1 cervical cancer underwent intracervical injection with radiocolloid and blue dye followed by sentinel node dissection and pelvic lymphadenectomy. The authors reported a detection rate of 97.8% and a sensitivity of 92%. There were only two false negatives discovered. The study concluded that sentinel node mapping is a sensitive method for detecting lymph node metastasis for women with early-stage cervical cancer. However, opponents have voiced concern that some nodal metastases may be missed if only the sentinel lymph nodes are removed. A high sensitivity of sentinel lymph nodes (SLN) for pelvic lymph node staging has been repeatedly shown in patients with cervical cancer. However, since only SLN are evaluated by pathologic ultra-staging, the risk of small metastases, including small macro metastases and micro metastases, in non-SLN is unknown. This can be a critical limitation for the oncological safety of abandoning a pelvic lymphadenectomy. Mapping sentinel lymph nodes is popular among gynecologist-oncologists, which lead to having fewer side effects in patients who suffer from cervical cancer. Thus, more researches are required to confirm the total removal of lymph nodes in patients with sentinel lymph nodes positive. The presence of an effective team (composed of an expert gynecologist- oncologist and nuclear medicine team) is an important factor to have a successful surgery with an acceptable diagnostic power, less invasive operations, and better clinical management [8-10].

Conclusion

Sentinel lymph node detection in patients with cervical cancer is a multidisciplinary procedure involving gynecologists, pathologists and nuclear medicine. Until the validation of the technique, lymphadenectomy will be performed in the same

surgical act to all patients in order to obtain data on the reliability of the procedure. According to the previous consensus, the defined validation parameters are at least 95% of the sentinel node identification rate and false-negative rate $\leq 5\%$. The validation of the technique will allow to avoid morbidity to patients with early stages and to select patients with affected lymph nodes candidates for radio chemotherapy without the need for radical pelvic surgery.

Acknowledgement

To the department of pathological anatomy of the Miguel Servet University Hospital for collaborating with us.

References

1. Cibula D, Oonk MH, Abu Rustum NR (2015) Sentinel lymph node biopsy in the management of gynecologic cancer. *Curr Opin Obstet Gynecol* 27(1): 66-72.
2. Casper T, Rovers MM, de Graaf C, Zusterzeel PLM, Bekkers RLM (2015) The sentinel node procedure in early stage cervical cancer, taking the next step; a diagnostic review. *Gynecol Oncol* 139(3): 559-567.
3. Bats AS, Buénerd A, Querleu D, Leblanc E, Daraï E, Morice P, et al. (2011) Diagnostic value of intraoperative examination of sentinel lymph node in early cervical cancer: a prospective, multicenter study *Gynecol Oncol* 123(2): 230-235.
4. Darlin L, Darlin L, Persson J, Bossmar T, Lindahl B, Kannist P, et al. (2010) The sentinel node concept in early cervical cancer performs well in tumors smaller than 2 cm. *Gynecol Oncol* 117(2): 266-269.
5. El-Ghobashy AE, Saidi S (2009) A Sentinel lymph node sampling in gynaecological cancers: techniques and clinical applications. *EUR J Surg Oncol*: 35(7): 675-685.
6. Levenback C Update on sentinel lymph node biopsy in gynecologic cancers *Gynecol Oncol* 111(2): 42-54.
7. Euscher ED, Malpica A, Atkinson EN, Levenback CF, Frumovitz M, et al. (2008) Ultra staging improves detection of metastases in sentinel lymph nodes of uterine cervix squamous cell carcinoma. *Am J Surg Pathol* 32(9): 1336-1343.
8. Bats AS, Buénerd A, Querleu D, Leblanc E, Daraï E, et al (Nov 2011) Diagnostic value of intraoperative examination of sentinel lymph node in early cervical cancer a prospective multicenter study *Gynecol Oncol* 123(2): 230-235.
9. Genevieve K, Lennox Allan Covens (2017) Can sentinel lymph node biopsy replace pelvic lymphadenectomy for early cervical cancer? *Gynecologic Oncology* 144: 16-20.
10. Kadkhodayan S, Hasanzadeh M, Treglia G, Azad A., Yousefi Z, et al. (2015) Sentinel node biopsy for lymph nodal staging of uterine cervix cancer: a systematic review and meta-analysis of the pertinent literature *Eur. J. Surg Oncol* 41: 1-20.



This work is licensed under Creative Commons Attribution 4.0 License

Submission Link: [Submit Article](#)

DOI: [10.32474/OAJRSD.2019.02.000141](https://doi.org/10.32474/OAJRSD.2019.02.000141)



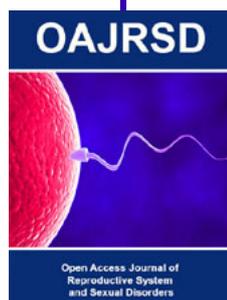

Open Access Journal of Reproductive System and Sexual Disorders

Assets of Publishing with us

- Global archiving of articles
- Immediate, unrestricted online access
- Rigorous Peer Review Process
- Authors Retain Copyrights
- Unique DOI for all articles